Internal Medicine Section

# Upper Gastrointestinal Bleed as a Manifestation of Poorly Differentiated Metastatic Squamous Cell Carcinoma of the Lung

RICHA BHARDWAJ<sup>1</sup>, GAURAV BHARDWAJ<sup>2</sup>, ARUN GAUTAM<sup>3</sup>, RAFFI KARAGOZIAN<sup>4</sup>

## **ABSTRACT**

Gastrointestinal (GI) metastasis from primary lung cancer is a rare clinical finding. Lung cancer most often metastasizes to the brain, bone, liver, and adrenal glands; with gastrointestinal involvement being very rare. We report a case of a 39-year-old female with a diagnosis of poorly differentiated Squamous Cell Carcinoma (SCC) of the lung presenting with dizziness and melena. Esophagogastroduodenoscopy (EGD) showed a bleeding mass in the stomach. Final biopsy report and Immunohistochemistry (IHC) of the specimen were consistent with SCC lung metastasis. While it is imperative to have a high clinical suspicion for GI metastasis in patients with primary lung cancer presenting with GI symptoms, it may be challenging to establish diagnosis. Endoscopy along with pathology and immunohistochemistry play a crucial role in differentiating primary GI malignancies from metastasis.

Keywords: Gastrointestinal hemorrhage, Lung neoplasm, Metastasis, Non-small cell carcinoma lung

# **CASE REPORT**

A 39-year-old female presented to the Emergency Department (ED) with complaints of dizziness and black tarry stools for one day. The patient had a significant smoking history (23 pack-year). Six weeks ago she was diagnosed with stage IV (T2N3M1) squamous cell carcinoma of the lung with extensive bone and lymph nodes metastases [Table/Fig-1]. The patient was started on a chemotherapy regimen of paclitaxel and carboplatin, along with denosumab and dexamethasone at the time of diagnosis. Her last chemotherapy session was held due to development of thrombocytopenia for which she had a platelet transfusion three days prior to ED arrival. On admission, initial workup revealed a haematocrit of 23.7%, hemoglobin of 7.9 gm/dL, and platelet count of 14,000/µl. She had a dark brown nasogastric tube output. Patient received two units of packed red blood cells and five units of platelets. At this point the gastroenterology team was consulted and they recommended an EGD to evaluate for upper G.I. bleed. Initial EGD revealed dark blood in the stomach with poor visualization of the fundus. No active bleeds were noticed and no source was identified. Patient continued to receive supportive care for the next two days with a continued drop in her hematocrit values. At that point a decision was made to perform a second EGD, which demonstrated a large ulcerated, friable mass measuring 6 cm × 6 cm in gastric fundus along with coffeeground material in in the stomach [Table/Fig-2]. Biopsy samples were taken with cold forceps for histology. Oesophagus and duodenum appeared normal on endoscopic examination.

Histopathological examination revealed poorly-differentiated squamous cell carcinoma consistent with the patient's known non-keratinizing squamous cell carcinoma of the lung [Table/Fig-3]. Immunohistochemical stains showed positive immunoreactivity for pan-keratin, p40, p63, and p16 and these findings were interpreted as metastasis from the patient's primary lung SCC.

Given the advanced disease of the patient, a decision was made to switch the patient's chemotherapy to Nivolumab due to its lower risk of thrombocytopenia. Radiation therapy to the stomach was also recommended. Fifteen cycles of 250 centigray (cGy) were scheduled for a total dose of 3,750 cGy. She received 13 of the intended 15 fractions of radiotherapy, however continued to have progression

of disease. Radiotherapy was held after her 13<sup>th</sup> session due to a significant decline in performance status. Patient subsequently died due to her widely metastatic lung cancer.

# **DISCUSSION**

Lung carcinoma is the leading cause of cancer death in the world and about 50% cases have distant metastasis at the time of diagnosis. Primary lung cancer frequently metastasizes to the nervous system (39%), bone (34%), liver (20%), respiratory system (18%), and adrenal gland (8%), while metastasis to gastrointestinal tract is rare [1]. The incidence of GI metastasis varies from 0.3%-

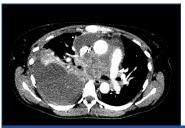

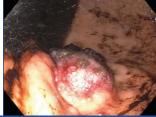

[Table/Fig-1]: Contrast CT chest shows an extensive mass involving the right lower lobe with lymphadenopathy involving the mediastinum and hila along with a moderate pleural effusion. [Table/Fig-2]: Endoscopic imaging showing an ulcerated, friable mass in the gastric fundus.

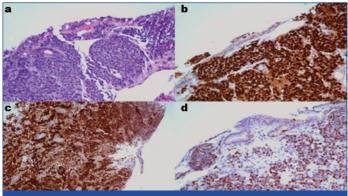

[Table/Fig-3]: a) A biopsy revealed oxyntic type gastric mucosa showing extensive involvement by poorly differentiated carcinoma with the patient's known poorly differentiated non- keratinizing squamous cell carcinoma testing positive for Immunohistochemical stains; b) p63; c) p16 and; d) p40.

1.77%. Autopsy studies generally have shown much higher incidence as compared to the clinical studies as most of the data comes from the autopsy studies with only rare symptomatic case reports being published [2-4]. Small bowel is the most common site for GI metastasis for all the histopathological types of primary lung cancer [5]. Lung cancer metastasis to the stomach is usually asymptomatic as it metastasizes mostly through hematogenous route in the submucosal plane. GI metastasis can clinically present with symptoms of upper abdominal pain (50%), anorexia (35%), anaemia (27%), nausea and vomiting (23%), occult blood and melena (23%) and hematemesis (19%) [6]. In the present case the patient presented with melena only. Therefore, GI symptoms in a known case of lung cancer should raise suspicion of an advanced metastatic disease.

There is no clear data on the metastatic patterns of the various histopathological types of lung cancer. Studies vary in their findings regarding the most common histopathological type of lung cancer metastasizing to the GI tract [7-9].

Diagnosis is usually established by using modalities like EGD, biopsy and imaging techniques like CT. Endoscopy in lung cancer is limited to those with suspicious symptoms. It is reasonable to speculate that routine endoscopy of all the lung cancer patients will lead to more frequent finding of metastasis to GI tract. This can lead to early diagnosis and accurate staging of the disease. Some studies have also explored the role of positron emission tomography in the diagnosis and management of these cases but it has not been well established [4,10]. Histopathological diagnosis with the use of immunohistochemical stains is the only reliable way to differentiate primary gastric malignancy from a metastatic gastric lesion coming from primary lung cancer [11]. TTF-1, p63, P40 and Napsin-A are the Immunohistochemical markers primarily used to differentiate lung SCC from lung adenocarcinoma [12,13]. These markers have been found to be particularly helpful in establishing histopathological diagnosis in complicated and poorly differentiated lung SCC cases or cases with limited tissue specimen availability [4,6,14,15]. In our case the IHC stain positivity for Pan-Keratin, p40, and p63 helped clinch the diagnosis as that of a metastatic lesion.

Upper GI bleeding in the setting of a metastatic lesion is generally diagnosed and treated by upper GI endoscopy or by surgical intervention. Endoscopic hemostasis can be achieved by using injection, bipolar or heater probe coagulation. Trans-catheter arterial embolization may be considered as a potential intervention to limit GI hemorrhage by selectively clotting the offending artery that feeds the tumor.

Radiotherapy (RT) is an effective modality to manage symptoms of pain and bleeding in patients with advanced primary gastric cancer who are not considered good candidates for palliative surgery or endoscopic procedures [16]. But there is no substantial evidence for the use of RT in gastric metastasis secondary to squamous cell carcinoma lung. RT may achieve hemostasis by inducing aggregation of platelets or by damage to the vascular endothelial cells [17].

# CONCLUSION

In conclusion, initial staging of the primary lung SCC cancer remains an important decisive factor in determining management.

A regular upper GI endoscopy in these patients can lead to more accurate disease staging that can be detrimental in formulating an appropriate therapeutic plan. While IHC remains a critical diagnostic tool in differentiating primary gastric cancer from gastric metastasis we need to understand that the IHC result interpretation should be done in the context of the overall clinical scenario. Gastric metastasis predict a grim prognosis in most lung cancer patients. Palliative treatment remains as the primary recommendation in stage IV disease with multiple organ metastasis.

## **ACKNOWLEDGEMENTS**

Thanks to Dr. Frank Bauer for providing the pathology images for this case report.

# REFERENCES

- [1] Riihimaki M, Hemminki A, Fallah M, Thomsen H, Sundquist K, Sundquist J, et al. Metastatic sites and survival in lung cancer. Lung Cancer. 2014;86(1):78-84.
- [2] Ryo H, Sakai H, Ikeda T, Hibino S, Goto I, Yoneda S, et al. Gastrointestinal metastasis from lung cancer. Nihon Kyobu Shikkan Gakkai zasshi. 1996;34(9):968-72.
- [3] Capasso L, Iarrobino G, R DA, Carfora E, Ventriglia R, Borsi E. Surgical complications for gastric and small bowel metastases due to primary lung carcinoma. Minerva chirurgica. 2004;59(4):397-403.
- [4] Rossi G, Marchioni A, Romagnani E, Bertolini F, Longo L, Cavazza A, et al. Primary lung cancer presenting with gastrointestinal tract involvement: clinicopathologic and immunohistochemical features in a series of 18 consecutive cases. Journal of Thoracic Oncology. 2007;2(2):115-20.
- [5] Berger A, Cellier C, Daniel C, Kron C, Riquet M, Barbier JP, et al. Small bowel metastases from primary carcinoma of the lung: clinical findings and outcome. The American Journal of Gastroenterology. 1999;94(7):1884-87.
- [6] Gao S, Hu XD, Wang SZ, Liu N, Zhao W, Yu QX, et al. Gastric metastasis from small cell lung cancer: a case report. World Journal of Gastroenterology. 2015;21(5):1684-88.
- [7] Antler AS, Ough Y, Pitchumoni CS, Davidian M, Thelmo W. Gastrointestinal metastases from malignant tumors of the lung. Cancer. 1982;49(1):170-72.
- [8] McNeill PM, Wagman LD, Neifeld JP. Small bowel metastases from primary carcinoma of the lung. Cancer. 1987;59(8):1486-89.
- [9] Yamada H, Akahane T, Horiuchi A, Shimada R, Shibuya H, Hayama T, et al. A case of lung squamous cell carcinoma with metastases to the duodenum and small intestine. International Surgery. 2011;96(2):176-81.
- [10] Yang CJ, Hwang JJ, Kang WY, Chong IW, Wang TH, Sheu CC, et al. Gastro-intestinal metastasis of primary lung carcinoma: clinical presentations and outcome. Lung Cancer. 2006;54(3):319-23.
- [11] Gonzalez-Tallon Al, Vasquez-Guerrero J, Garcia-Mayor MA. Colonic metastases from lung carcinoma: a case report and review of the literature. Gastroenterology Res. 2013;6(1):29-33.
- [12] Nobre AR, Albergaria A, Schmitt F. p40: A p63 isoform useful for lung cancer diagnosis – a review of the physiological and pathological role of p63. Acta Cytologica. 2013;57(1):1-8.
- [13] Gurda GT, Zhang L, Wang Y, Chen L, Geddes S, Cho WC, et al. Utility of five commonly used immunohistochemical markers TTF-1, Napsin A, CK7, CK5/6 and P63 in primary and metastatic adenocarcinoma and squamous cell carcinoma of the lung: a retrospective study of 246 fine needle aspiration cases. Clinical and Translational Medicine. 2015;4:16.
- [14] Okazaki R, Ohtani H, Takeda K, Sumikawa T, Yamasaki A, Matsumoto S, et al. Gastric metastasis by primary lung adenocarcinoma. World Journal of Gastrointestinal Oncology. 2010;2(10):395-98.
- [15] Brunnström H, Johansson L, Jirström K, Jönsson M, Jönsson P, Planck M. Immunohistochemistry in the differential diagnostics of primary lung cancer. An Investigation Within the Southern Swedish Lung Cancer Study. Am J Clin Pathol. 2013;140(1):37-46.
- [16] Kondoh C, Shitara K, Nomura M, Takahari D, Ura T, Tachibana H, et al. Efficacy of palliative radiotherapy for gastric bleeding in patients with unresectable advanced gastric cancer: a retrospective cohort study. BMC Palliative Care. 2015;14:37.
- [17] Rosenberg RD, Aird WC. Vascular-bed-specific hemostasis and hypercoagulable states. The New England Journal of Medicine. 1999;340(20):1555-64.

### PARTICULARS OF CONTRIBUTORS:

- 1. Resident, Department of Internal Medicine, University of Connecticut, Farmington, Connecticut, USA.
- 2. Research Student, Department of Internal Medicine, University of Connecticut, Farmington, Connecticut, USA.
- 3. Resident, Department of Internal Medicine, University of Connecticut, Hartford, Connecticut, USA.
- 4. Attending Physician, Department of Gastroenterology and Hepatology, University of Connecticut, Farmington, Connecticut, USA.

### NAME, ADDRESS, E-MAIL ID OF THE CORRESPONDING AUTHOR:

Dr. Richa Bhardwaj, 24 Park Place APT B6E, Hartford, Connecticut, USA. E-mail: dr.richabhardwaj@gmail.com

FINANCIAL OR OTHER COMPETING INTERESTS: None.

Date of Submission: Jan 28, 2017 Date of Peer Review: Mar 22, 2017 Date of Acceptance: May 15, 2017 Date of Publishing: Jun 01, 2017