Evaluation of Lacrimal Gland Dimensions and Volume in Turkish Population with Computed Tomography

Radiology Section

ERDOGAN BULBUL¹, ALPER YAZICI², BAHAR YANIK³, HASMET YAZICI⁴, GULEN DEMIRPOLAT⁵

ABSTRACT

Introduction: Computed tomography (CT) is a widespread method for evaluating head and neck pathologies. The lacrimal glands (LGs) are usually visible in routine head and neck CT scans. LG pathologies usually manifests with changes in gland sizes, so it is important to know the normal values of the LG dimensions and volume. The LG sizes may change with age, gender and race. The normal values of LG dimensions and volume in Turkish population was not reported before.

Aim: The aim of this study was to evaluate the dimensions and volumes of the LGs by CT in a Turkish population.

Materials and Methods: Two hundred seventeen consecutive paranasal CT scans of subjects evaluated retrospectively. Measurements of LG dimensions were performed in axial and coronal paranasal CT images. The LG volume was calculated with Aquarius software by outlining the gland in all consecutive axial images.

Results: Four hundred orbits of 200 subjects were included to the study. The mean axial LG length in right and left orbits were $16.2\pm2.0 \text{ mm}$ and $16.0\pm2.0 \text{ mm}$ and the mean axial width of the right and left orbits were $4.1\pm0.7 \text{ mm}$ and $4.0\pm0.7 \text{ mm}$. The right and left LG mean values for coronal length and width were equal $18.3\pm2.2 \text{ mm}$ and $4.1\pm0.7 \text{ mm}$ respectively. The mean LG volume was $0.617\pm0.210 \text{ cm}^3$ in right and $0.597\pm0.197 \text{ cm}^3$ in the left orbits. There were statistically significant differences in the axial width and volume of the LG according to sides, however there was no significant difference according to gender. Age and LG measurements were negatively correlated.

Conclusion: Our study may serve as a guide to determine the average values of the LG measurements in Turkish population and find out the orbital pathologies that involves the LG.

Keywords: Orbital pathologies, Orbital measurement, Head and neck imaging

INTRODUCTION

The lacrimal glands (LGs) are paired, almond-shaped structures, located at the upper-outer portions of orbits, adjacent to the lateral and superior rectus muscles [1]. The LG is a target tissue especially in autoimmune and granulomatous diseases. Changes in LG size may be helpful in diagnosis of these atypical and difficultly identified pathologies [2,3]. Therefore evaluating the LG sizes in computed tomography (CT) scan which is an accessible and widespread method in head and neck imaging, may enable early diagnosis and treatment of mentioned pathologies [4]. Previous studies stated that LG dimensions and volumes may change with age, gender and race [5]. Hence knowledge the normal dimensions and volumes of healthy LGs according to ethnicities may be helpful early diagnosis of gland pathologies in routine radiologic procedures.

Previous studies only evaluated either gland dimensions or volume and to the best of our knowledge, there is no report in which gland dimensions and volume were presented together. In addition, normal LG dimensions and volume in non-diseased orbits of the Turkish population has not been established up to date.

AIM

In this study, we aimed to evaluate the dimensions and volume of non-diseased LG in a Turkish population, the relationship of measurements with laterality, age and gender and compared our results with previous studies.

MATERIALS AND METHODS

Institutional ethics committee approval was obtained prior to this retrospective study. Two hundred seventeen consecutive paranasal CT scans, performed in Balkesir University Education and Training Hospital between August 2013 and January 2014 were evaluated. CT scans of subjects whom are equal or older than 18-year-old without any orbital pathology were included in the study. Both sides

of all subjects were evaluated separately. Subjects with a history of trauma, infiltrating or inflammatory lesions, even if the lesion was unilateral, were excluded. CT exams were performed with a 64-slice scanner (Toshiba Aquilion 64, Otawara, Japan) in routine 0.5mm slice-thickness paranasal CT protocol. Coronal reformatted images were constituted with DICOM imaging viewer (Aquarius 3D Workstation, Tera Recon, San Mateo, CA, USA). Both axial and coronal images were evaluated with a soft-tissue algorithm [6]. One image for measuring gland dimensions was chosen from axial and coronal images, in which LG was the largest.

LG dimensions were calculated with the method described by Tamboli et al., in magnified images [Table/Fig-1-3] [6]. Two radiologists independently evaluated 20 random CT scans. After interobserver agreement was determined, one radiologist performed the remaining measurements. In the selected axial image, the length was calculated from the most-anterior tip to the most-posterior tip of the gland. The width was calculated from the medial to lateral edge at the widest location perpendicular to the length in the same image [Table/Fig-1]. In the selected coronal image, the length was calculated from the most-superior tip to the most-inferior tip. The width was calculated perpendicular to the length at the widest location from the medial edge to lateral edge [Table/Fig-2]. The volume of the LG was measured from axial images. The gland was outlined with a free-hand technique by the pencil tool in all consecutive images including the LG [Table/Fig-3]. The volume of selected area was calculated by the software (Aquariousi Ntuition edition, version 4.6; TeraRecon, San Mateo, CA, USA).

Shapiro-Wilk test was used for evaluation of the normality distributions of each gland dimensions volume. Each sides of orbit were analyzed separately. Independent sample t-test was used for evaluating differences in laterality and gender. The Pearson correlation test was used for determining the relationship between LG volume and age. Interobserver intraclass correlation coefficient

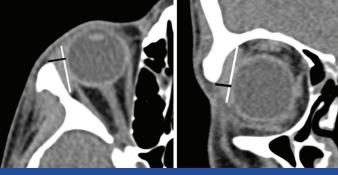

[Table/Fig-1]: White line represents the axial length and black line represents the axial width in the axial CT image. [Table/Fig-2]: White line represents the coronal length and black line represents the coronal width in the coronal CT image

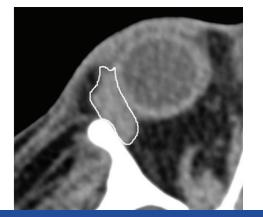

[Table/Fig-3]: The lacrimal gland was outlined with pencil tool in the axial image (white line).

(ICC) was calculated with the ICC interpretations described by Landis and Koch [7].

RESULTS

Four hundred orbits of 200 subjects included to the study. Male to female ratio was 113/87. The mean age was 40.56 ± 16.33 years (18-86). There was no statistical difference at the age of males (40.94 ± 17.41) and females (40.07 ± 14.90) (p=0.71).

Lacrimal Gland Measurement

The dimensions and volume were normally distributed in the right and left orbits [Table/Fig-4]. The mean LG axial lengths were 16.2 ± 2.0 mm in the right orbit and 16.0 ± 2.0 mm in the left orbit. The axial width was 4.1 ± 0.7 mm in the right orbit and 4.0 ± 0.7 mm in the left orbit. The right and left mean values for coronal length and width were equal 18.3 ± 2.3 mm and 4.1 ± 0.7 mm respectively. The axial width of LG in right side was significantly higher than the left side (p=0.03). There was no statistically significant difference in the other dimensions between both sides. When intergender difference was evaluated, only the axial width was statistically significantly larger in males (p=0.05); whereas there was no statistically significant difference in axial length, coronal width and coronal length.

The mean LG volume was 0.617 ± 0.210 cm³ in right orbits and 0.597 ± 0.197 cm³ in the left orbits [Table/Fig-5]. There was a statistically significant difference between both sides (p<0.01). The volumes were similar in both genders without any statistical significance (p>0.6 for both sides).

There was negative correlation between age and LG dimensions and volume which was statistically significant (p=0.001 and r>-0.351) [Table/Fig-6].

Interobserver Agreement

The interobserver agreement was assessed after 20 LG dimension and volume measurements were performed by two radiologists.

The measurements of the two observers showed an excellent agreement with an ICC >0.760 for each calculation including axial, coronal length and width and volumes.

DISCUSSION

Both magnetic resonance imaging (MRI) and CT can be used effectively for detection of LG pathologies [3,8-10]. It is important to reveal the anatomic characteristics of LGs because much pathology such as sarcoidosis, Sjögren disease, thyroid ophthalmopathy, benign and malign tumors manifest with changes in LG sizes [3,9,10]. Apart from evaluation of the gland particularly, knowing the gland size and imaging characteristics is also important since LG might fall into the head and neck radiologic examination.

Previous studies in the literature reported different LG sizes between different ethnicities. Tamboli et al., published the first study establishing non-diseased LG dimensions with CT [6]. They calculated LG dimensions in Caucasian patients with normal LGs. Significant difference was observed only in mean coronal length between the right and left orbits, other dimensions were similar between two sides. The second study describing non-diseased LG dimensions with CT was published by Lee et al., in a Korean population with normal LGs [11]. They suggested that the axial and coronal width were slightly larger in the left orbits.

In our study, the axial length, coronal length and coronal width were similar in both right and left sides, and no statistically significant difference was observed. Statistically significant difference was found only in axial width between right and left orbits (p=0.03). The axial length in both orbits in our study was larger than the previous studies [Table/Fig-7]. The other dimensions were variable. The coronal length was longer and axial and coronal widths were shorter than that observed by Tamboli et al., in a Caucasian population [6]. According to the study of a Korean population, the axial width was equal with the right orbits but smaller in the left in our study [11]. Coronal width was larger and coronal length was shorter in our study in both sides when compared to the study reported by Lee et al [11]. The results of the current study might implicate the importance of the national difference in normal values of LG dimensions.

In a previous study, Avetisov et al., calculated LG volume with ultrasound in healthy subjects [12]. LG volume was reported in a range of 0.66 to 1.0cm³. In the first study to report the LG volume in CT imaging, Bingham et al., calculated the normal LG volumes in a Caucasian population [13]. LG volume measurement with MRI was

	Percentiles								
Measurement	Mean	SD	5%	10%	25%	50%	75%	90%	9 5%
Right orbit									
Axial Length	16.2	2.0	12.8	13.6	15.0	16.3	17.5	18.5	19.0
Axial Width	4.1	0.7	3.0	3.2	3.6	4.1	4.6	5.1	5.3
Coronal Length	18.3	2.3	14.4	15.8	16.9	18.5	19.7	21.2	21.7
Coronal Width	4.1	0.7	3.0	3.2	3.7	4.1	4.5	5.0	5.5
Left eye	Left eye								
Axial Length	16.0	2.0	12.3	13.2	14.9	16.1	17.2	18.6	19.2
Axial Width	4.0	0.7	2.9	3.1	3.5	4.0	4.4	4.9	5.1
Coronal Length	18.3	2.3	14.4	15.4	17.0	18.3	19.8	20.9	22.0
Coronal Width	4.1	0.7	3.0	3.3	3.6	4.1	4.5	4.9	5.4
[Table/Fig-4]: Descriptive statistics for lacrimal gland dimensions of the right and left orbits in millimeters.						and			

	Percentiles								
Measurement	Mean	SD	5%	10%	25%	50%	75%	90%	95%
Right orbit	0.617	0.20	0.30	0.35	0.47	0.60	0.76	0.90	0.98
Left orbit	0.597	0.21	0.30	0.34	0.44	0.58	0.71	0.88	0.95
[Table/Fig-5]: Descriptive statistics for lacrimal gland volumes of the right and left orbits in cubic centimeters.									

Age	No	Vol (cm ³)	SD		
18-29	58	0.757	0.196		
30-39	43	0.674	0.194		
40-49	42	0.561	0.147		
50-59	30	0.520	0.147		
≥ 60	27	0.401	0.138		
Total	200	0.615	0.209		
[Table/Fig-6]: Distribution of right lacrimal gland volumes according to age					

	Caucasian [6] Tamboli et al.	Korean [11] Lee et al.	Current study			
Right eye						
Axial Length	14.7	14.9	16.2			
Axial Width	5.1	4.1	4.1			
Coronal Length	17.7	20.9	18.3			
Coronal Width	5.2	3.6	4.1			
Left eye						
Axial Length	14.5	14.7	16.0			
Axial Width	4.8	4.3	4.0			
Coronal Length	16.9	20.7	18.3			
Coronal Width	5.2	3.8	4.1			

[Table/Fig-7]: The mean lacrimal gland dimensions in different ethnicities in millimeters

Ethnicity			Vol	SD	
Middle Eastern[5]	Bukhari et al.,	(n=367)	0.743	0.332	
Indian [5]	Bukhari et al.,	(n=35)	0.776	0.371	
Asian [5]	Bukhari et al.,	(n=13)	0.883	0.394	
African [5]	Bukhari et al.,	(n=84)	0.870	0.342	
Caucasian [13]	Bingham et al.,	(n=134)	0.696	0.261	
Current study		(n=200)	0.617	0.217	
[Table/Fig-8]: The mean lacrimal gland volumes in different ethnicities in cubic centimeters					

also recently published. In this study, beyond being the first study to evaluate LG with MRI, they had the chance to compare LG volumes in different ethnicities and found that volume changes significantly according to the ethnical origin [5]. The results of our study support the finding of Bukhari et al., since our measurements in Turkish population was approximately 11.5-17.0% smaller compared to the different ethnicities in these two studies [5] [Table/Fig-8].

Bingham et al., did not report significant difference between males and females similar to the present study results [13]. But Bukhari et al., reported higher gland volume in women [5]. In our study there was no statistically significant difference between gender.

The laterality had no effect in volumetric measurements of LGs in Bingham et al., [13] study. However, similar to our study, Bukhari et al., had found right gland volumes to be larger than the left [5].

Obata showed that lacrimal gland atrophy and fibrosis correlated with increasing age [14]. Studies both performed with MRI and CT

reported a decrease in the lacrimal gland sizes with increasing age [5,6,13]. Also, in our study, there was a negative correlation between age and gland dimensions and volume. Decrease of LG volume was correlated with all axial and coronal dimensions.

LIMITATIONS

Our study has some limitations. First of all LG and surrounding tissue densities may cause a challenge, in measuring gland dimensions and volume in CT imaging. However, Bukhari et al., calculated LG volumes in both CT and MRI of 36 patients and reported no significant difference in two modalities [5]. The second limitation was the retrospective nature of our study that did not allow us to choose MRI or CT imaging.

CONCLUSION

In conclusion this study may serve a guide in determining the normal values of LG dimensions and volume in Turkish population. In this study LG dimensions and volume are showed some differences from previous studies performed in various ethnicities. Further studies may be helpful in determining normal values and ranges of healthy LG dimensions and volume in different ethnicities.

REFERENCES

- Lorber M. Gross characteristics of normal human lacrimal glands. Ocul Surf. 2007;5:13-22.
- [2] Rabinowitz MP, Halfpenny CP, Bedrossian EH. The frequency of granulomatous lacrimal gland inflammation as a cause of lacrimal gland enlargement in patients without a diagnosis of systemic sarcoidosis. Orbit. 2013;32:151-55.
- [3] Jung WS, Ahn KJ, Park MR, Kim JY, Choi JJ, Kim BS, et al. Theradiologicalspectrum of orbitalpathologiesthatinvolvethelacrimalglandandthelacrimalfossa. *Korean J Radiol.* 2007;8:336-42.
- [4] Voyatzis G, Chandrasekharan L, Francis I, Malhotra R. The importance of clinician sreviewing CT scans in suspected lacrimal gland disease causing eyelid swelling, even if radiologists previously interpreted them as normal. *Open Ophthalmol* J. 2009;11:26-28.
- [5] Bukhari AA, Basheer NA, Johariy HI. Age, gender, and interracial variability of normal lacrimal gland volume using MRI. *Ophtal Plast Reconstr Surg.* 2014;30:388-91.
- [6] Tamboli DA, Harris MA, Hogg JP, Realini T, Sivak-Callcottet JA. Computed tomography dimensions of the lacrimal gland in normal caucasian orbits. *Ophthal Plast Reconstr Surg.* 2011;27:453-56.
- [7] Landis JR, Koch GG. The measurement of observer agreement for categorical data. *Biometrics*.1977;33:159-74.
- [8] Ueno H, Ariji E, Izumi M, Uetani M, Hayashi K, Nakamura T. MR imaging of the lacrimal gland. Age-related and gender-dependent changes in size and *structure*. *Acta Radio*. 1996;37:14-19.
- [9] Harris MA, Realini T, Hogg JP, Sivak-Callcott JA. CT dimensions of the lacrimal gland in Graves orbitopathy. *Ophthal Plast Reconstr Surg.* 2012;28:69-72.
- [10] Izumi M, Eguchi K, Uetani M, Nakamura H, Takagi Y, Hayashi K, et al. MR features of thelacrimalgland in Sjögren's syndrome. *Am J Roentgenol*. 1998;170:1661-66.
- [11] Lee JS, Lee H, Kim JW, Chang M, Park M, Baek S. Computed tomographic dimensions of the lacrimal gland in healthy orbits. J Craniofac Surg. 2013;24:712-15.
- [12] Avetisov SE, Kharlap SI, Markosian AG, Safonova TN, Likhvantseva VG, Nasnikovallu. Ultrasound spatial clinical analysis of the orbital part of the lacrimal gland in health. *Vestn Oftalmol.* 2006; 22:14-16.
- [13] Bingham CM, Castro A, Realini T, Nguyen J, Hogg JP, Sivak-Callcott JA. Calculated CT volumes of lacrimal glands in normal caucasian orbits. *OphthalPlast Reconstr Surg.* 2013;29:157-59.
- [14] Obata H. Anatomy and histopathology of the human lacrimal gland. Cornea. 2006;25:82-89.

PARTICULARS OF CONTRIBUTORS:

- 1. Asistant Professor, Department of Radiology, Balikesir University, School of Medicine, Balikesir, Turkey.
- 2. Asistant Professor, Department of Ophthalmology, Balikesir University, School of Medicine, Balikesir, Turkey.
- 3. Professor, Department of Radiology, Balikesir University, School of Medicine, Balikesir, Turkey.
- 4. Asistant Professor, Department of Otolaryngology, Balikesir University, School of Medicine, Balikesir, Turkey.
- 5. Associate Professor, Department of Radiology, Balikesir University, School of Medicine, Balikesir, Turkey.

NAME, ADDRESS, E-MAIL ID OF THE CORRESPONDING AUTHOR: Dr. Erdogan Bulbul,

Balikesir University, Tip Fakultesi, Cagis Yerleskesi, Bigadic Yolu 17.Km, Altieylul/ Balikesir/ Turkey. E-mail: drerdoganbulbul@yahoo.com

FINANCIAL OR OTHER COMPETING INTERESTS: None.

Date of Submission: Aug 18, 2015 Date of Peer Review: Oct 30, 2015 Date of Acceptance: Nov 24, 2015 Date of Publishing: Feb 01, 2016