Evaluation of Cyclosporine A with β-TCP in the Treatment of Human Infra bony Defects – A Randomized Controlled Pilot Study

JYOTSNA AMALAKARA¹, KRISHNAJANEYA REDDY², HARITHA AVULA³, ASHANK MISHRA⁴, BUTCHIBABU KALAKONDA⁵, RUCHI PANDEY⁶

ABSTRACT

Introduction: Cyclosporine A (CsA), an immunosuppressant, is considered a life saver drug in organ transplant cases. It has also been tested in animal and human studies for periodontal applications as it selectively inhibits T lymphocyte proliferation, Interleukin-2 (IL-2) and other cytokine production, without any effect on T suppressor cells, thereby suppressing the cell mediated immunity and suppressing the inflammation. Inflammatory and immunological responses have been found to be decreased and bone formation is found to be increased in immunosuppressed animals. CsA is also supposed to potentiate osseous regeneration due to increase in the bone alkaline phosphatase levels and a direct activating effect on osteoblasts.

Aim: The present study was aimed at evaluating locally administered low dose of CsA which is potent immunosuppressant along with β -Tricalcium phosphate (β -TCP) in comparison with β TCP alone, in the treatment of human infrabony defects, over a period of six months.

Materials and Methods: Thirty two systemically healthy chronic periodontitis patients with infrabony defects were included in the

randomized, controlled, parallel arm study and were allocated into either Group A (n =16), patients treated with β -TCP + CsA (2 mg) or Group B (n =16), patients treated with β -TCP. Clinical parameters [Relative Attachment Level (RAL), Probing Depth (PD), Gingival Recession (GR)] and radiographic parameters were measured at baseline and six months postoperatively. Statistical analysis was done using SPSS version 16 software. Student's paired and independent t-test were used for intra and inter-group analysis.

Results: Both Group A and Group B showed statistically significant improvements in clinical and radiographic parameters from base line to six months post-operatively. The Clinical Attachment Level (CAL) gain, Linear Bone Growth (LBG) and Percentage Bone Fill (% BF) were 2.38±1.12 mm, 1.90±1.48 mm and 49.83±29.23 mm in Group A and 2.57±1.22 mm, 2.03±1.16 mm and 62.84±29.70 mm in Group B respectively, inter group comparison showed no statistically significant difference.

Conclusion: Both the groups revealed statistically significant improvement in clinical and radiographic parameters and adjunctive use of CsA did not prove beneficial.

Keywords: Alloplast, Immunosuppressant, Periodontal disease regeneration

INTRODUCTION

Treatment of periodontitis involves non-surgical periodontal therapy aimed at eliminating the aetiological factors like bacterial flora responsible for inflammation, but has a shortcoming as it only limits the progression of disease where as surgical therapy, is directed at resolving the defects and has the capacity to enhance periodontal regeneration [1,2]. Periodontal regeneration refers to the restoration of supporting tissues of the teeth, which are the alveolar bone, cementum and periodontal ligament to their original healthy levels, before the tissue destruction occurred [3].

Various modalities that enhance periodontal regeneration include numerous graft materials derived from both natural and synthetic sources and Guided Tissue Regeneration (GTR). An alloplast is a synthetic graft or inert foreign body implanted into the tissues. Bioceramic alloplasts have a composition similar to that of bone comprising primarily of calcium phosphate, with proportion of calcium and phosphate. The two most widely used forms of bioceramic alloplasts are tricalcium phosphate and hydroxyapatite [4]. A porous form of calcium phosphate viz., β -TCP is the most commonly used alloplastic periodontal regenerative material. It serves as biological filler which is partially resorbable and allows bone replacement [5].

Many management options are available in the armory of a peri-

odontist including surgical as well as non-surgical therapy, regenerative techniques and the most latest tissue engineering technology has also been included [6]. Not satisfied with the traditional weapons the researchers have turned towards novel pharmacological molecules and bone sparing agents to combat periodontal disease [6]. Pharmacological agents like alendronate, simvastatin, teriparatide and Cyclosporine A (CsA) are extensively used in general medicine for varied indications. They have also been found to influence periodontal tissue healing and improved alveolar bone repair/regeneration [7].

One of such novel drugs viz., CsA, an immunosuppressant, considered a life saver drug in organ transplant cases has been tested in animal and human studies for periodontal applications [8]. CsA selectively inhibits T lymphocyte proliferation, IL-2 and other cytokine production, without any effect on T suppressor cells. Hence, it suppresses cell mediated immunity suppressing the inflammation [9]. Inflammatory and immunological responses have been found to be decreased and bone formation is found to be increased in immunosuppressed animals. CsA has the potential to enhance osseous regeneration due to it's ability to increase bone alkaline phosphatase levels and a direct activating effect on the bone forming cells that is the osteoblasts [8,10].

Taking into account the effects of the drug and the available evi-

VISIT I (-4 or 6weeks)	Clinical parameters, Indices	
	SRP and Oral hygiene instructions	> PRE-IMPLANTATION
▼ VISIT II (-2weeks)	Oral hygiene instructions	
	Clinical parameters, Indices	
VISIT III (0)	Baseline radiograph	BASELINE (SURGERY)
VISIT III (0)	Oral hygiene instructions	
ļ	Suture removal	
VISIT IV (1week)		
	Post-operative evaluation	
	Oral hygiene instructions	
VISIT V (2weeks)	Recording of any adverse events	
	Oral hygiene instructions.	
VISIT VI (1 month)	Recording of any adverse events	
	Recording of indices	POST-IMPLANTATION
ţ	Oral hygiene instructions	
VISIT VII (3month)	Recording of indices	
	Oral hygiene instruction	
VISIT VIII (6 months)	Clinical parameters	
	Recording of indices	
	Post-operative radiograph	

[Table/Fig-1]: Flow chart of the study.

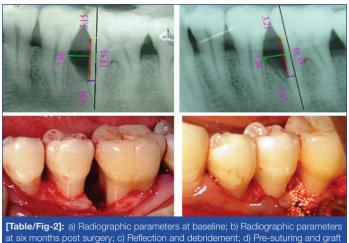

at six months post surgery; c) Reflection and debridement; d) Pre-suturing and gra placement.

dence of success of local application of CsA in animal studies and a lone human study, [11-15] an attempt was made in the present study to evaluate the efficacy of CsA (2 mg) as an adjunct to β -TCP for regenerative treatment of periodontal infrabony defects.

MATERIALS AND METHODS

The present study was designed as a randomized, controlled, parallel arm, pilot study, evaluating the use of CsA with β -TCP or β -TCP alone in the management of periodontal infrabony defects. The study was conducted from December 2012 to March 2014. Ethical clearance (Reg no.225/sscds/IRB-E/2011) was obtained from the Institutional Ethics Committee of Sri Sai College of Dental Surgery, Vikarabad, Telangana, India. The study design comprised of eight visits, two during pre-implantation, one during implantation and five visits during post-implantation phase [Table/Fig-1]. Neither the

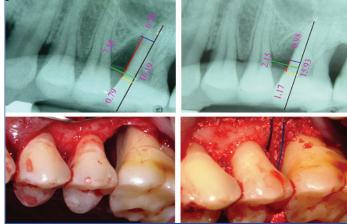

[Table/Fig-3]: a) Radiographic parameters at baseline; b) Radiographic parameters at six months post surgery; c) Reflection and debridement; d) Presuturing and graft placement.

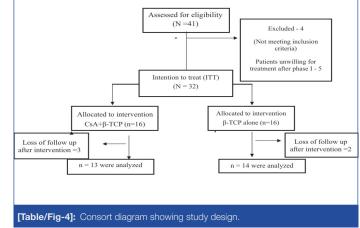

patient nor the investigator who assessed the outcomes was aware of the group assignment, thereby assuring double-blindness.

Population Screening

A total of 41 patients were assessed for the eligibility, of which 37 patients were selected based on the inclusion and exclusion criteria.

Patient Criteria

Systemically healthy patients with chronic periodontitis, age ranging from 18-60 years, with at least one tooth having PD and CAL ≥5 mm associated with radiographic evidence of angular bone loss and an infrabony defect of ≥3 mm, were included in the study [16]. Vital teeth or teeth treated with root canal therapy were considered. Patients with good oral hygiene, presenting with Full-Mouth Plaque Scores (FMPS) and Full-Mouth Bleeding Scores (FMBS) ≤20%, were included. Immunocompromised patients, patients with known allergy to immunosuppressants, patients on usage of drugs like calcium channel blockers, antifungal agents, glucocorticoids and HIV protease inhibitors like indinavir were excluded. Pregnant or lactating mothers, smokers and patients with a history of periodontal surgery in respect to the study tooth, within one year were excluded from the study. Teeth with mobility greater than grade II [17] and furcation involvement (class II and class III) [18] or with clinical signs of untreated acute infection at surgical site, were excluded.

After the Cause Related Treatment (CRT), patients were explained about the study and written informed consent was obtained. Five patients were excluded as they were reluctant to participate in the study. Thus 32 (16 male and 16 female) patients were randomly assigned into Group A and Group B by computer generated block randomization. Jyotsna Amalakara et al., Cyclosporine A and β-TCP in Human Infra Bony Defects

Baseline parameters	Group A (N=13)	Group B (N= 14)	p-value
Mean age	32.06	29.68	
PD (mm)	7.31±1.18	7.64±1.45	0.518 (NS)
RAL (mm)	10.85±1.57	11.57±1.83	0.281 (NS)
GR (mm)	0.38±0.87	0.50±0.65	0.698 (NS)
FMPS %	16.81±3.61	16.91±3.48	0.938 (NS)
FMBS %	16.98±2.73	17.61±2.32	0.528 (NS)
MGI	0.28±0.11	0.28±0.09	0.975 (NS)
Defect depth (mm)	3.68±0.93	3.68±0.93	0.998 (NS)
Defect location:	10	6	
Number in maxilla Number in mandible	6	10	
Defect associated	12	13	
tooth multi-rooted teeth Single-rooted teeth	4	3	

[Table/Fig-5]: Comparison of baseline, clinical and radiographic defect characteristics between both the groups. S: Statistically significant (p ≤0.05)*, NS: No statistical significance (p>0.05)

			Baseline	six months post- operative	p-value
		Mean±SD	Mean±SD		
Group	Group A	PD(mm)	7.31±1.18	4.69±1.25	<0.001; (S)*
		RAL(mm)	10.85±1.57	8.54±2.07	<0.001; (S)*
		GR(mm)	0.38±0.87	0.62±1.04	0.082 (NS)
	CEJ- BD(mm)	5.46±1.12	3.56±1.22	0.001 (S)*	
		DD(mm)	3.68±0.93	1.61±0.91	<0.001 (S)*
		CEJ- AC(mm)	1.78±1.00	1.95±1.05	0.196 (NS)
	В	PD(mm)	7.64±1.45	4.71±1.73	<0.001; (S)*
		RAL(mm)	11.57±1.83	9.00±2.11	<0.001; (S)*
		GR(mm)	0.50±0.65	0.86±0.86	0.055 (NS)*
		CEJ- BD(mm)	5.78±1.32	3.75±1.93	<0.001 (S)*
		DD(mm)	3.68±0.66	1.62±1.04	<0.001 (S)*
		CEJ- AC(mm)	2.10±1.21	2.05±1.17	0.707 (NS)*

[Table/Fig-6]: Intra-group analysis of primary clinical and radiographic parameters for both the groups using the student's paired t test. S: Statistically significant (p≤0.05)*, NS: No statistical significance (p>0.05)

Implant Material

In Group A, β –TCP was mixed with CsA powder (2 mg), and in Group B, β –TCP alone was placed locally in the infrabony defects. The clinical and radiographic images have been shown in [Table/ Fig-2a-d, 3a-d].

Clinical Parameters

The clinical parameters PD, Relative Attachment Level (RAL) and Gingival Recession (GR) were assessed at baseline and 6 months post-operatively. FMPS [19], FMBS and Modified Gingival Index (MGI) [20] at baseline, one month, three months and six months post-operatively were recorded to the nearest millimeter with the help of a UNC-15 probe on a prefabricated occlusal stent [21]. The clinical outcome parameters, Clinical Attachment Level Gain (CAL-G), Probing Depth Reduction (PD-R) and Change in Gingival Recession (CGR) were assessed at six months post-operatively.

Radiographic Parameters

Intra-oral Periapical Radiographs (IOPAR) of the selected teeth were taken using long cone paralleling technique at baseline and six months post-surgery [Table/Fig.-2a,b, 3a,b]. The Rinn XCP film holding paralleling device was used to position the films throughout

Outcome parameters	Group A	Group B	p-value	
CAL-G	2.38±1.12mm	2.57±1.22mm	0.082 (NS)	
PD-R	2.62±1.05mm	2.93±1.27mm,	0.196 (NS)	
CGR	-0.23±0.44mm	-0.36±0.63mm	0.707 (NS)	
LBG	1.90±1.48mm	2.03±1.16 mm	0.798 (NS)	
%BF	49.83±29.23%	62.84±29.70 %	0.156 (NS)	
C-ACP	-0.17±0.43mm	-0.05±0.56 mm	0.698 (NS)	
[Table/Fig-7]: Inter-group analysis of primary clinical and radiodgraphic parameters between both the groups. S: Statistically significant (p≤0.05)*, NS: No statistical significance (p>0.05)				

the study. The radiographs were digitized and analyzed using AutoCAD software.

The anatomical landmarks of the intrabony defect were selected on the radiographs based on the criteria set by Schei O et al., [22], which included Cemento Enamel Junction (CEJ), Alveolar Crest (AC) and Base of the Defect (BD). An auxiliary line was drawn in the direction of tooth axis (AUX1) and a secondary auxiliary line (AUX2) was drawn from AC, perpendicular to the AUX1 line. The distance from the point where AUX2 crossed the CEJ-BD line to the base of the defect was measured as defect depth. Radiographic assessment was made to assess the outcome parameters, Linear Bone Growth (LBG), %BF and Change in Alveolar Crest Position (C-ACP) [23].

Surgical Procedure

After a pre-surgical rinse, the surgical area was swabbed with antiseptic and the operative site was anesthetized with 2% xylocaine hydrochloride with 1:100000 adrenaline. Full thickness mucoperiosteal flaps were reflected using the periosteal elevator. A thorough surgical debridement of the osseous defect was performed using Gracey curettes. Once the debridement was complete, the vertical defect depth (from the bottom of the defect to the alveolar crest), was recorded. Then the defect site was scraped with a periosteal elevator for the procurement of patient's blood, which was mixed with implant material. In Group A, [Table/Fig-2c,d] β-TCP with CsA (2 mg) powder was placed in the defects, unlike group B [Table/Fig-3c,d] where β -TCP alone was placed. Prior to the graft placement pre-suturing was done with 4-0 prolene suture. The presutured mucoperiosteal flaps were repositioned and secured with interrupted sutures. The surgical area was protected and covered with non-eugenol (Coe pack) periodontal dressing. Post-operative antibiotics, viz., amoxicillin 500 mg thrice daily for five days, and analgesics ibuprofen (400 mg) and paracetemol (500 mg), eight hourly as needed were prescribed for all the patients. Appropriate postoperative instructions were given to the patients. Patients were recalled after one week for the removal of periodontal dressing and sutures. Symptoms regarding discomfort, pain, swelling, and fever were asked and recorded.

STATISTICAL ANALYSIS

Statistical analysis was done using SPSS version 16 software. A p-value of <0.05 was considered statistically significant. Intra group analysis of FMPS, FMBS, MGI, PD, RAL, GR, CEJ-BD, DD and CEJ-AC using Student's paired t-test and inter-group analysis of CAL-G, PD-R, CGR, LBG, C-ACP, %BF was done using Student's independent t-test.

RESULTS

Each patient was considered as a unit for evaluation of results. Out of 32 patients, 27 patients completed the six months follow up. Three patients from Group A and two patients from the Group B, were lost to follow up. Three of them migrated to distant places and two were unwilling to come for the postoperative follow up visits (consort diagram [Table/Fig-4]. In all the patients, healing

Jyotsna Amalakara et al., Cyclosporine A and $\beta\mbox{-TCP}$ in Human Infra Bony Defects

was uneventful and there were no systemic or local complications and adverse effects. Both the groups were evenly matched at the beginning of the study with reference to clinical and radiographic parameters as well as demographic details [Table/Fig-5]. Except for indices, which were measured at baseline, three months and six months, all other clinical and radiographic parameters were measured at baseline and six months.

Clinical Parameters

The outcome parameters (CAL-G, PD-R, and CGR) were calculated and compared for both the groups. For Group A, mean PD, RAL and GR were 7.31 ± 1.18 mm, 10.85 ± 1.57 mm, 0.38 ± 0.87 mm and at six months postoperatively were 4.69 ± 1.25 mm, 8.54 ± 2.07 mm, 0.62 ± 1.04 mm respectively. For Group B, mean PD, RAL and GR were 7.64 ± 1.45 mm, 11.57 ± 1.83 mm, 0.50 ± 0.65 mm and at six months postoperatively were 4.71 ± 1.73 mm, 9.00 ± 2.11 mm, 0.86 ± 0.86 mm respectively. Intra-group comparisons of mean PD and RAL from baseline to six months post-operatively was statistically significant for both the test (p<0.001) and control groups (p<0.001). Intra-group comparison of mean GR from baseline to six months postoperatively was not statistically significant for both test (p=0.082) and control groups (p=0.055) [Table/Fig-6].

The mean values for PD-R, CAL-G and CGR were 2.62 ± 1.05 mm, 2.38 ± 1.12 mm, -0.23 ± 0.44 mm respectively for Group A and 2.93 ± 1.27 mm, 2.57 ± 1.22 mm, -0.36 ± 0.63 mm respectively for Group B. Inter-group comparison for PD-R, CAL-G and CGR revealed no statistical significance for Group A as compared to the Group B (p> 0.05) [Table/Fig-7]. Intra-group comparisons of mean FMPS, FMBS and MGI at baseline, three months and six months showed statistically significant difference for both the groups (p<0.001). Inter-group comparison showed no statistical significance of neither FMPS, FMBS nor MGI (p>0.05).

Radiographic Parameters

Final outcome parameters (LBG, %BF, C-ACP) were calculated from the primary radiographic parameters for both the groups. Intra group comparison of mean CEJ-BD, DD from baseline to six months postoperatively for both the groups was statistically significant (p<0.001), whereas, intra group comparison of CEJ-AC from baseline to six months post-operatively for both the groups revealed no statistical significance with p-value, 0.196 (Group A) and 0.707 (Group B) [Table/Fig-6].

LBG, % BF, and C-ACP were 1.90 ± 1.48 mm, $49.83\pm29.23\%$, -0.17±0.43 mm for Group A and 2.03 ± 1.16 mm, $62.84\pm29.70\%$ and -0.05±0.56 mm for Group B. Inter-group comparison of mean LBG, % BF and C-ACP revealed no statistical significant difference between the groups (p>0.05) [Table/Fig-7].

DISCUSSION

Previous in vitro and animal studies have shown distinct effects of CsA on alveolar bone. Despite the contradicting reports, based on Four favourable studies by Fu E, Zhang DW, Horowitz MC, Ekelund AL [11,12,15,24] and a lone human trial [13], CsA was envisaged and used in the present study. In the present study, combination of CsA A with β -TCP has not shown significant CAL gain, PDR, LBG and %BF than β -TCP alone. The results of the present study are at variance with the study by Dhawan S et al., who used CsA in conjunction with DFDBM, showed a greater linear bone fill of 3.8±0.31 mm compared to DFDBM alone (3.06±0.30 mm) [13].

The lack of clinical and radiographic benefit could be attributed to no significant effect of locally administered CsA (2 mg) on periodontal regeneration. The lack of adverse reactions, such as allergies, abscesses, or rejection of the implanted materials, suggest that both the graft and the locally administered CsA were well tolerated confirming the safety of the drug.

The beneficial bone activity of CsA is reported to be dose dep-

endent. While smaller doses enhance bone formation (0.5- 2 mg) [11-14], larger doses appear to result in bone resorption (15-30 mg). In an animal study by Movsowitz C et al., systemic administration of CsA, 7-15 mg/kg body weight resulted in improved bone formation and a 30 mg/kg body weight produced toxic skeletal demineralization [25]. In comparison, the present study used a miniscule amount of CsA (2 mg) which appears to be too low for bone enhancement and not enough to trigger bone resorption. Probably the local dosage needs to be progressively increased to a safe level and at the same time not to increase at the expense of attracting the demineralizing effect. While most of the animal studies favoured CsA action in modifying the bone metabolism, few isolated and sporadic investigations [12,13] studied its effects on combating the antigenic potential of graft materials, like tissue inflammation and foreign body reaction after DFDBM transplantation.

A Chinese study [12], stated that the methods like deep freezing, freeze drying and gamma radiation to make the allografts free from immunogenicity and disease transmission, interferes with bone healing and mechanical properties of allografts, unlike addition of CsA to allograft. Despite the limitations of the study, results showed improvement in the bone defects in both the groups, once again confirming the efficacy of carrier material used. The improvement was in accordance with the previous studies, where β -TCP treated subjects showed better results compared to open flap debridement [26].

Clinical Implications and Future Perspectives of the Study: Cyclosporine with its critical dose dependent actions and lack of any adverse effects can be taken for consideration in further preclinical research to fine tune its benefits and formulate commercially viable preparations that can be feasible in periodontal regeneration. Longterm follow-up studies with histological examination and a larger sample will be detrimental to corroborate the efficacy of cyclosporine in periodontal regeneration.

LIMITATION

The major limitation of the present study was lack of evidence based well documented human clinical trials supporting the beneficial effects of Cyclosporine. There was only a lone human trial [13] that could be relied on. In the attempt to evaluate the regenerative potential of cyclosporine, we had to consider previous in vitro and animal studies that have shown beneficial effects of cyclosporine on alveolar bone, considered a shortcoming. Another limitation was a six month follow up period, post the management of periodontal osseous defects treated with cyclosporine. Ideally, a follow-up period of one year is beneficial to appreciate radiographic evidence of bone fill. But considering the difficulties in handling patients in a rural background, our study was limited to a six month follow up.

CONCLUSION

Both the groups (β -TCP+CsA and β -TCP alone) showed statistically significant improvement in clinical and radiographic parameters, at the end of six month from the baseline. The addition of CsA to β -TCP did not provide any additional benefit for the treatment of infrabony defects. The lack of clinical benefit could be attributed to reported contradictory effects of locally administered CsA and its dose dependent action on periodontal regeneration.

ACKNOWLEDGEMENTS

Authors would like to specially thank our beloved teacher Dr. Jayakumar Avula Emeritus professor, Sri Sai College Of Dental Surgery, Vikarabad for his helping hand in this study. The authors also thank Sri Venkateshwara College of Pharmacy, Madhapur, Hyderabad, Telangana, India for helping us procure CsA from Concord Biotech Ltd., Ahmedabad, Gujarat, India, and IFGL Bio Ceramics Ltd., Kolkata, West Bengal, India for supplying β -TCP.

 # β-TCP was supplied by IFGL Bio Ceramics Ltd., Kolkata, West Bengal India.

- 2. ¥ Cyclosporine was supplied by Concord Biotech Ltd., Ahmedabad, Gujarat, India.
- 3. + Dentsply Ltd., Addlestone, UK.
- 4. ‡ 2008, Autodesk India Pvt. Ltd., Mumbai, Maharashtra, India.

REFERENCES

- [1] Ivanoskii S. Periodontal regeneration. Aust Dent J.2009; 54:S118-S128.
- [2] AAP. Position Paper. Periodontal regeneration. J Periodontol.2005;76:1601-22.
 [3] Newman MG. Takei HT, Klokkevold PR, Carranza FA. Clinical Periodontology.
- 10th ed. St. Louis: Saunders; 2009. pp. 968-90. [4] Cortellini PC, Pini Prato G, Tonetti MS. Periodontal regeneration of human
- infrabony defects. I. Clinical measures. J Periodontol. 1993;64:254-60.
 [5] Nasr HF, Aichelmann-Reidy ME, Yukna, RA. Bone and bone substitutes. Periodontol 2000.1999;19.74-86.
- [6] Kumar AJ, Anumala N, Avula, H. Novel and often bizarre strategies in the treatment of periodontal disease. J Ind Soc Periodontol, 2012;16:4-10.
- [7] del PoZo E, Zapf J. Skeletal growth and bone density as sensitive parameters in experimental arthritis: Effect of cyclosporin A. Bone. 1994;15:625-28.
- [8] Wilmink JM, Bras J, Surachno S, van Heyst JL, van der Horst JM. Bone repair in cyclosporin-treated renal transplant patient. Transplantation Proceedings. 1989;21:1492-94.
- [9] Koebler N, Reuther J, Kirchner T, Priesnitz B, Sebald W. Osteoinductive, morphologic and biochemical properties of autolyzed, antigen extracted, allogenic human bone. J Oral Maxillofacial Surg. 1993;51:1346-57.
- [10] Bonnin MR, Gonzalez MT, Grino JM, Cruzado JM, Bover J, Martinez JM et al. Changes in serum osteocalcin levels in the follow up of kidney transplantation. Ann Clin Biochem. 1997;34: 651-55.
- [11] Fu E, Tseng Y, Shen EC, Hsieh YD, Chiang CY. Effects of low dose cyclosporine on osteogenesis of human demineralized bone grafts in a surgically created mandibular defect in rats. J Periodontol. 2003;74:1136-42.
- [12] Zhang DW, Pei GX, Jing XW, Zhang CC. To compare the effects of cyclosporineimpregnated bone allograft (CAB) and freeze-dried bone allograft (FDAB) in repairing radial defects in rabbits. J South Med Univ. 2010;30:266-69.

- [13] Dhawan S, Dhawan R, Gill AS, Sikri P. Comparison of the regenerative potential of an allograft used alone and that in conjunction with an immunosuppressive drug in the treatment of human periodontal infrabony defects: A clinical and radiological study. Ind J Dent Res. 2010;21:557-63.
- [14] Fu E, Hsieh YD, Nieh S, Wikesjo UM, Liu D. Effects of cyclosporin-A on alveolar bone: A experimental study in the rat. J Periodontol. 1999;70:189-94.
- [15] Horowitz MC and Friedlender GE. Induction of specific T-cell responsiveness to allogenic bone. J Bone Joint Surg Am. 1991;73:1157-68.
- [16] Cortellini P, Tonetti MS. Improved wound stability with a modified minimally invasive surgical technique in the regenerative treatment of isolated interdental intrabony defects. J Clin Periodontol. 2009;36:157–63.
- [17] Miller SC. Textbook of Periodontia (Oral Medicine). 2nd edition. Philadelphia: The Blakiston Co. 1943; pp.103.
 - [18] Glickman I. Clinical Periodontology. Philadelphia: Saunders;1953.
 - [19] O'Leary TJ, Drake RB, Naylor JE. The plaque control record. J Periodontol 1972:43:38.
 - [20] Lobene RR, Weatherford T, Ross NM, Lamm RA, Menaker L. A modified gingival index for use in clinical trials. Clin Prev Dent. 1986;8:3-6.
 - [21] Isidor F, Karring T, Atttstorm R. Reproducibility of pocket depth and attachment level measurements when using a flexible splint. J Periodontol. 1984;11:662-68.
 - [22] Schei O, Waerhaug J, Lovdal A, Arno A. Alveolar bone loss as related to oral hygiene and age. J Periodontol. 1959;30:7-16.
 - [23] Eickholz P, Horr T, Klien F, Hassfeld S, Kim T. Radiographic parameters for prognosis of periodontal healing of intrabony defects. Two different definitions of defect depth. J Periodontol. 2004;75: 399-407.
 - [24] Ekelund AL, Nilsson O. Effects of Cyclosporin- A on bone turnover and on resorption of demineralized bone matrix. Clin Orthop Relat Res. 1996;326:127-34.
 - [25] Movsowitz C, Epstein S, Fallon M, Ismail F, Thomas S. Cyclosporin-A in vivo produces severe osteopenia in rats: Effect of dose and duration of administration. Endocrinology. 1988;123:2571-77.
 - [26] Jayakumar A, Rajababu P, Rohini S, Butchibabu K, Naveen A, Krishnajaneya Reddy P et al. Multi-centre, randomized clinical trial on efficacy and safety of recombinant human platelet-derived growth factor with β-tricalcium phosphate in human intra-osseous periodontal defects. J Clin Periodontol. 2011;38:163-72.

PARTICULARS OF CONTRIBUTORS:

- 1. Senior Lecturer, Department of Periodontology, Sri Balaji Dental College, Hyderabad, Telangana, India.
- 2. Professor and Head, Department of Periodontology, Sri Sai College of Dental Surgery, Vikarabad, Telangana, India.
- 3. Professor and Head, Department of Periodontology, Sri Balaji Dental College, Hyderabad, Telangana, India.
- 4. Reader, Department of Periodontology, Sri Sai College of Dental Surgery, Vikarabad, Telangana, India.
- 5. Assistant Professor, Department of Periodontology, Sri Sai College of Dental Surgery, Vikarabad, Telangana, India.
- 6. Reader, Department of Periodontology, Sri Sai College of Dental Surgery, Vikarabad, Telangana, India.

NAME, ADDRESS, E-MAIL ID OF THE CORRESPONDING AUTHOR:

Dr. Jyotsna Amalakara

F.No. 204, Balaji Bhavan Apartments, 6th Phase KPHB Colony, Hyderabad-500072, Telangana, India. E-mail: jyotsna.amalakara1986@gmail.com

FINANCIAL OR OTHER COMPETING INTERESTS: None.

Date of Submission: Aug 8, 2016 Date of Peer Review: Sep 24, 2016 Date of Acceptance: Nov 4, 2016 Date of Publishing: Jan 01, 2017